CASE #3: A 78 YRS WOMAN WITH MEDIATINAL LYMPHADENOPATHY

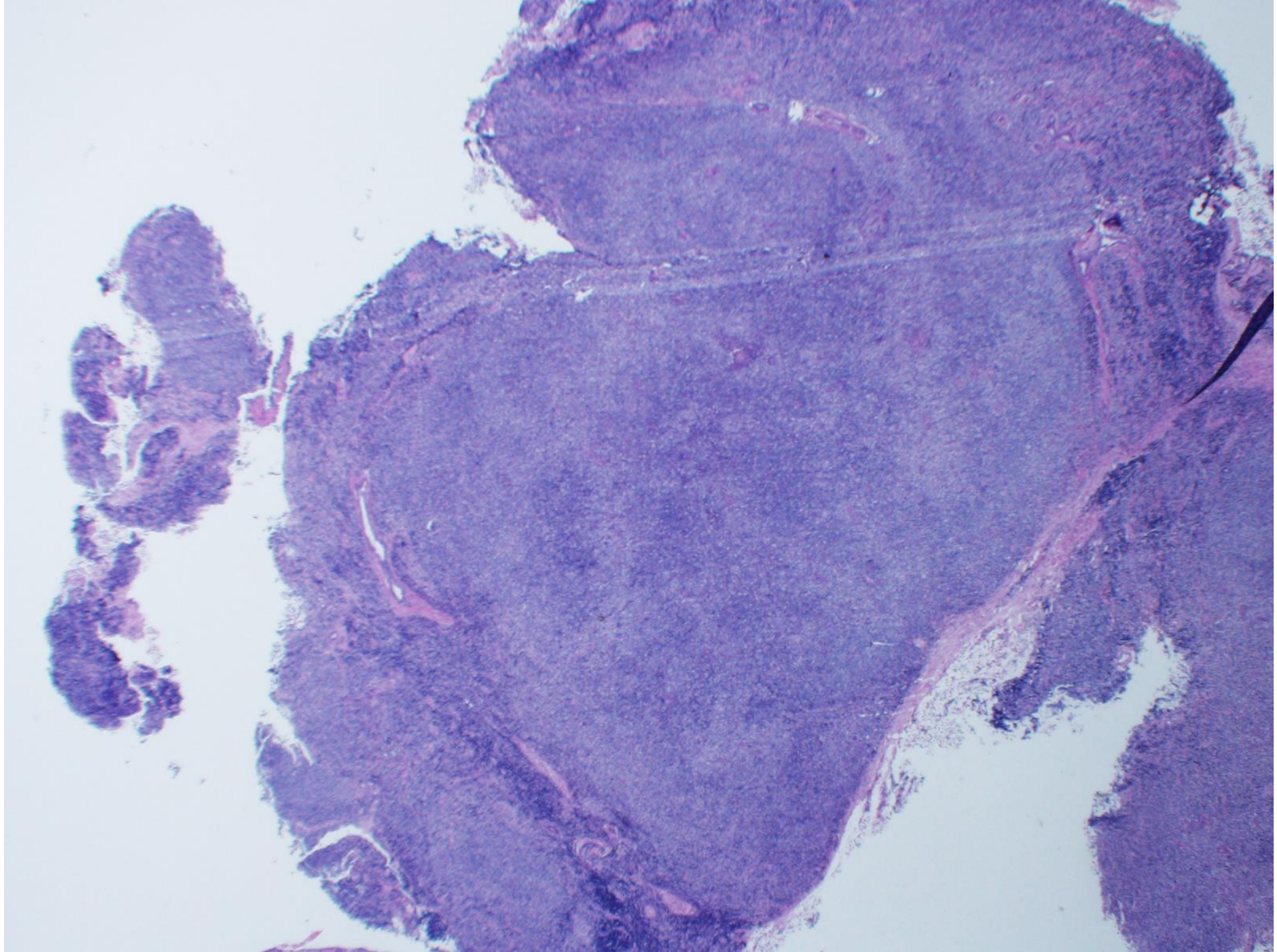

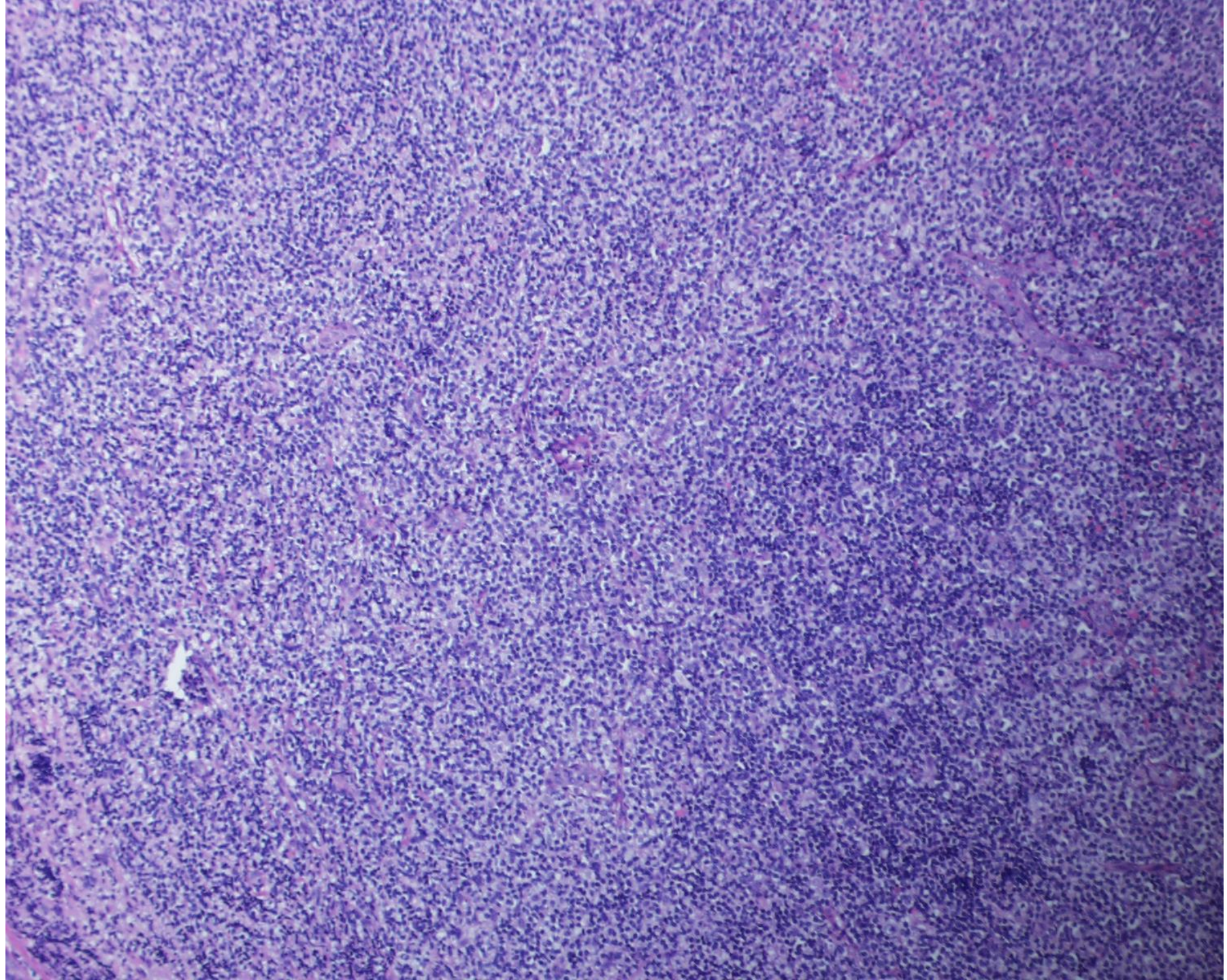

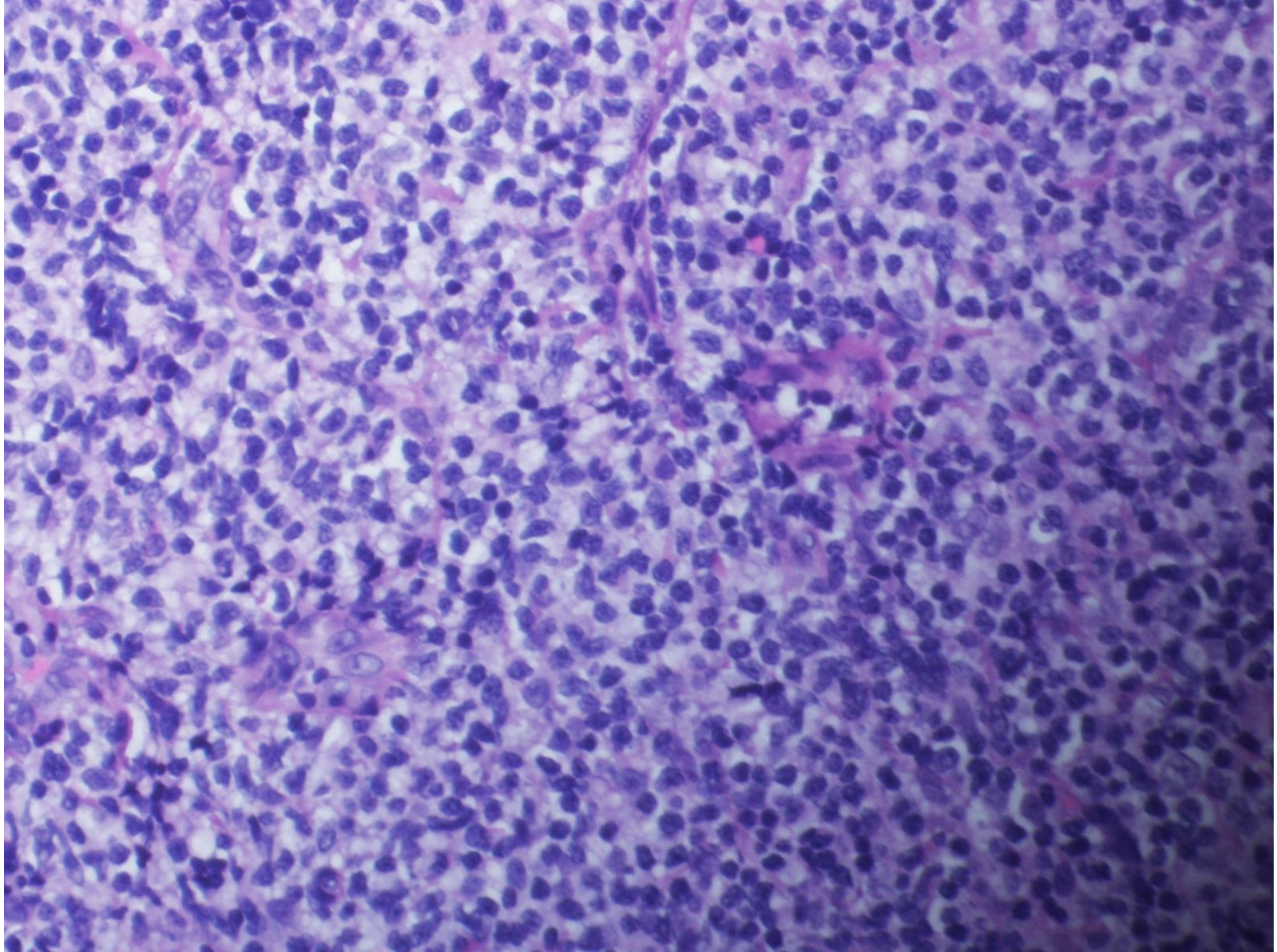

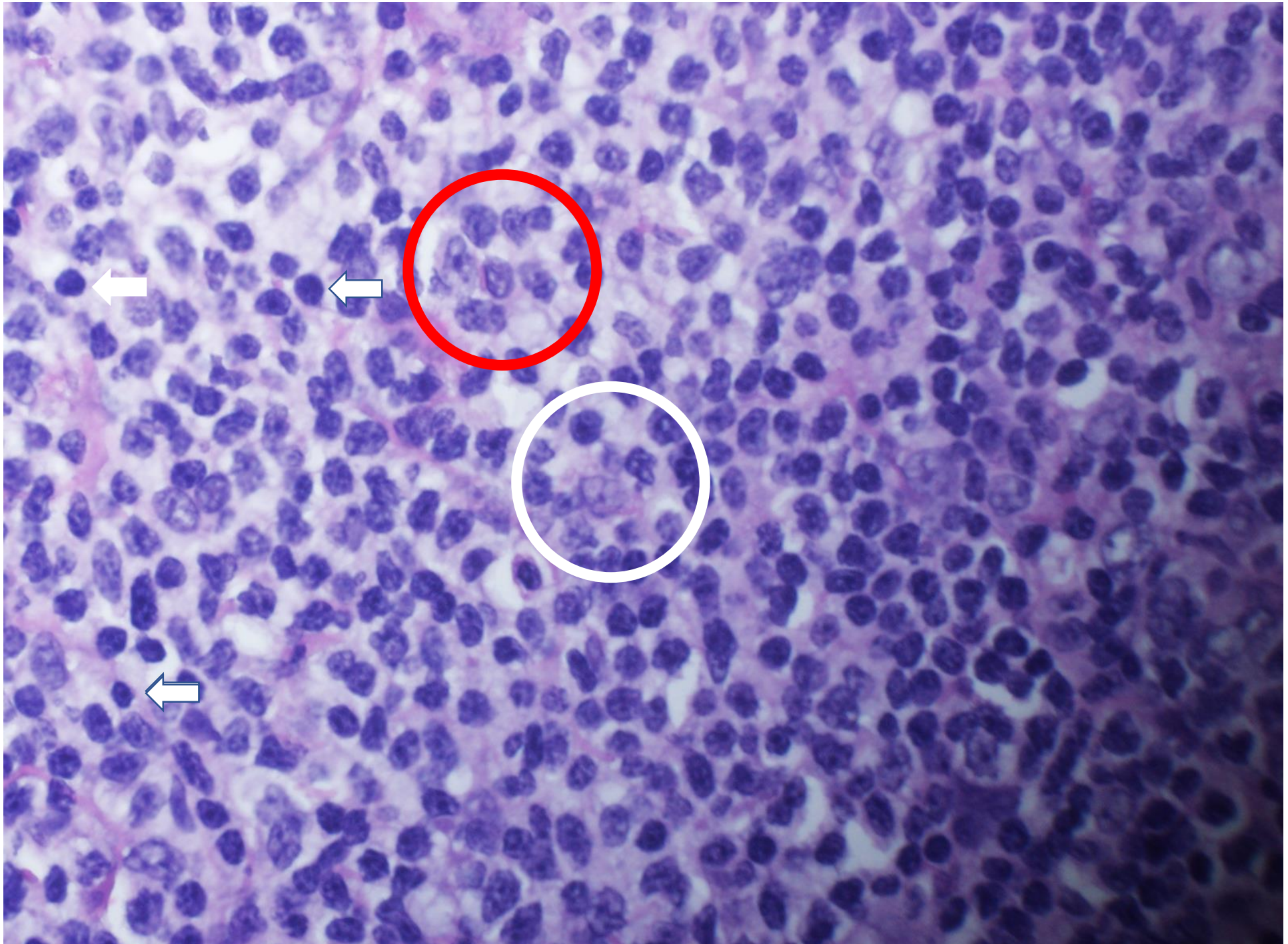

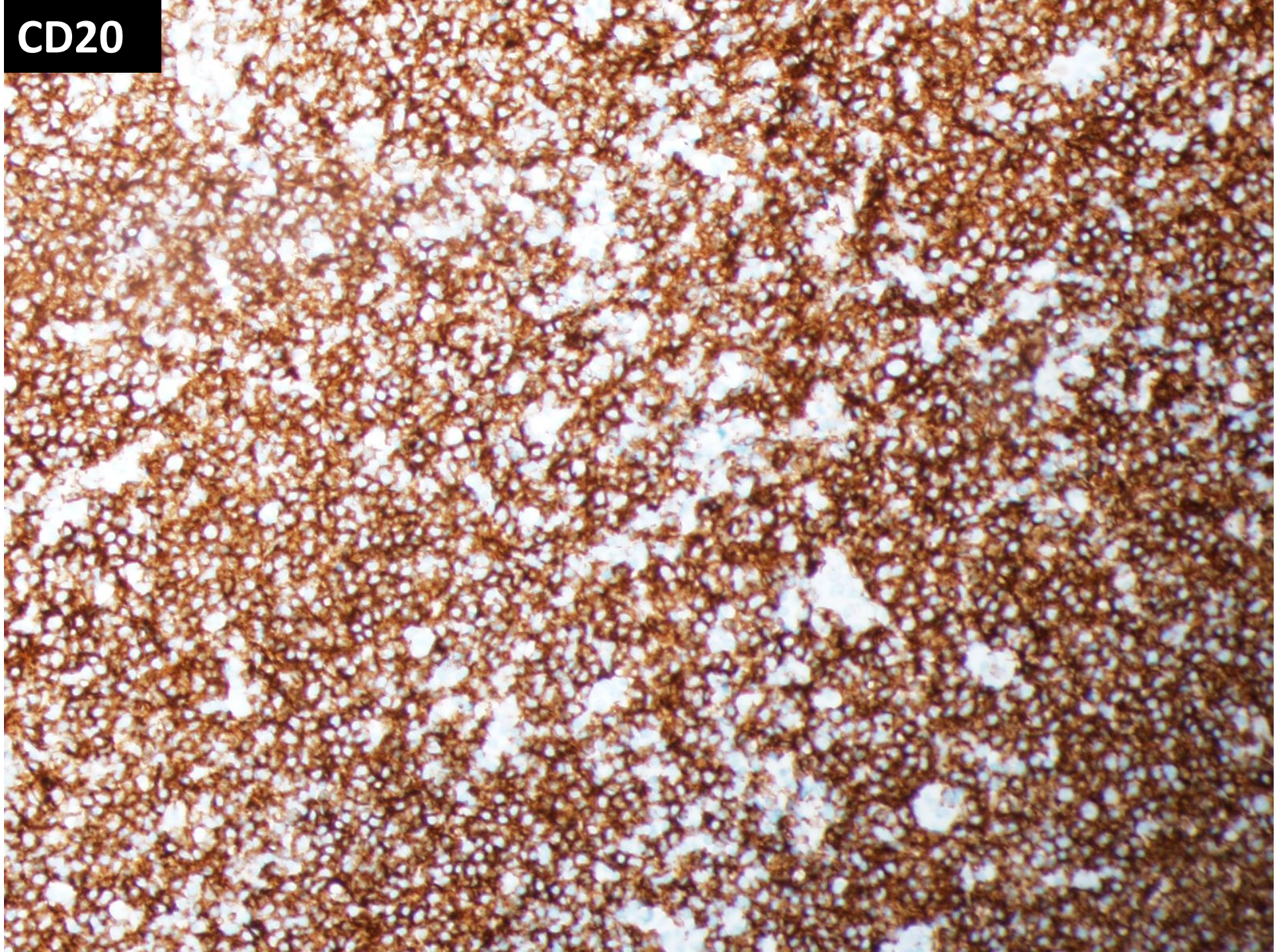
CD20

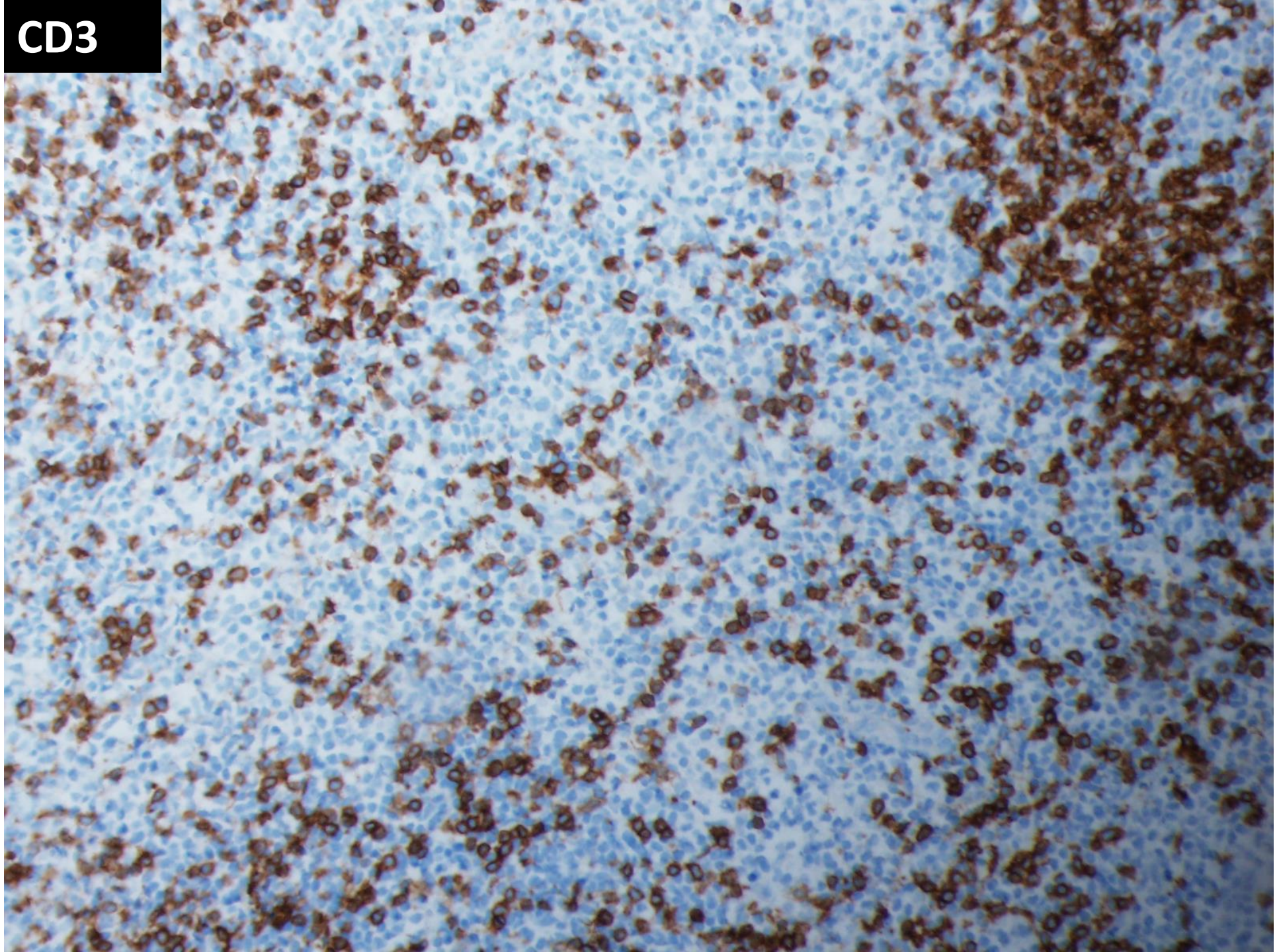
CD3

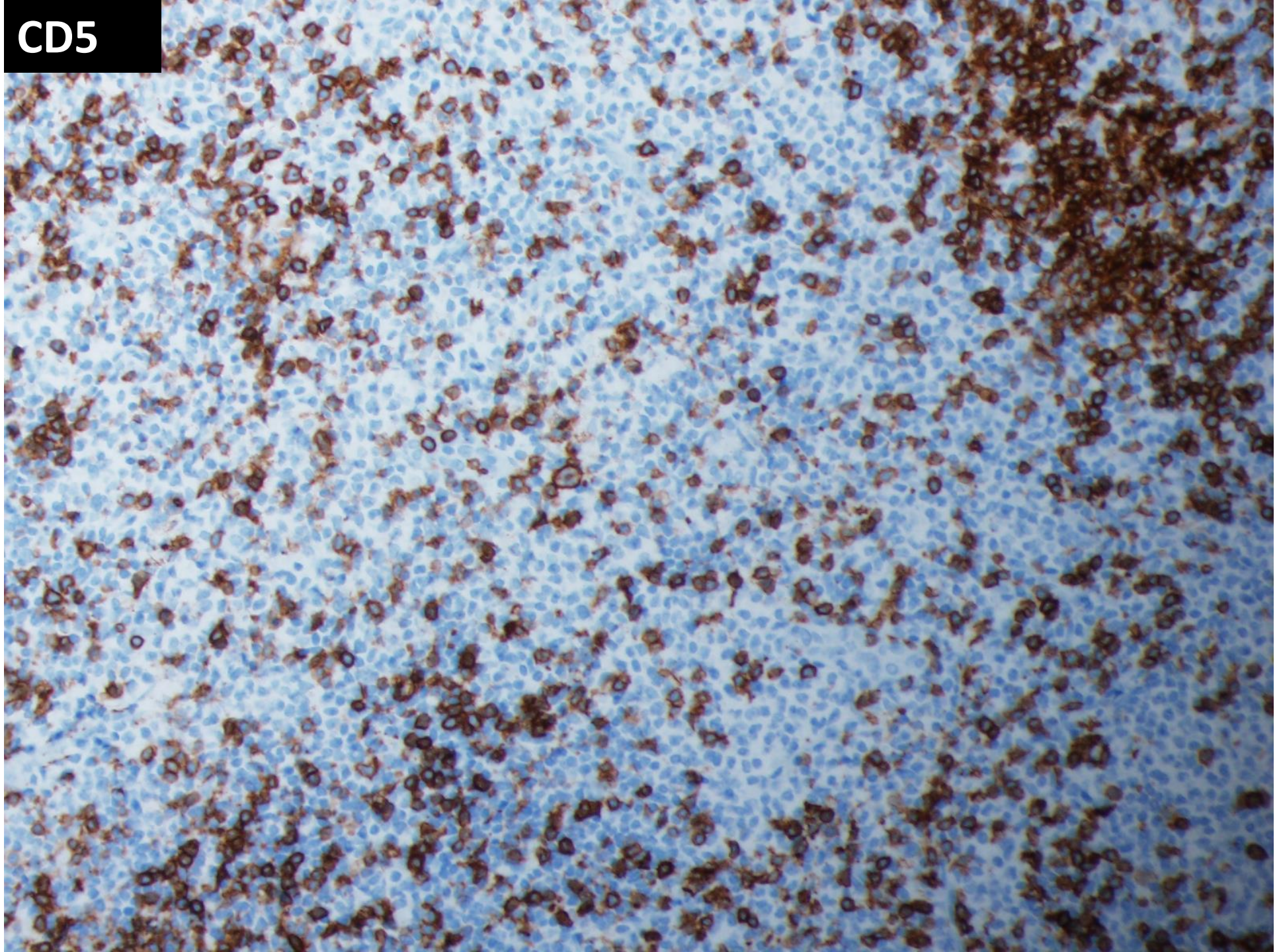
CD5

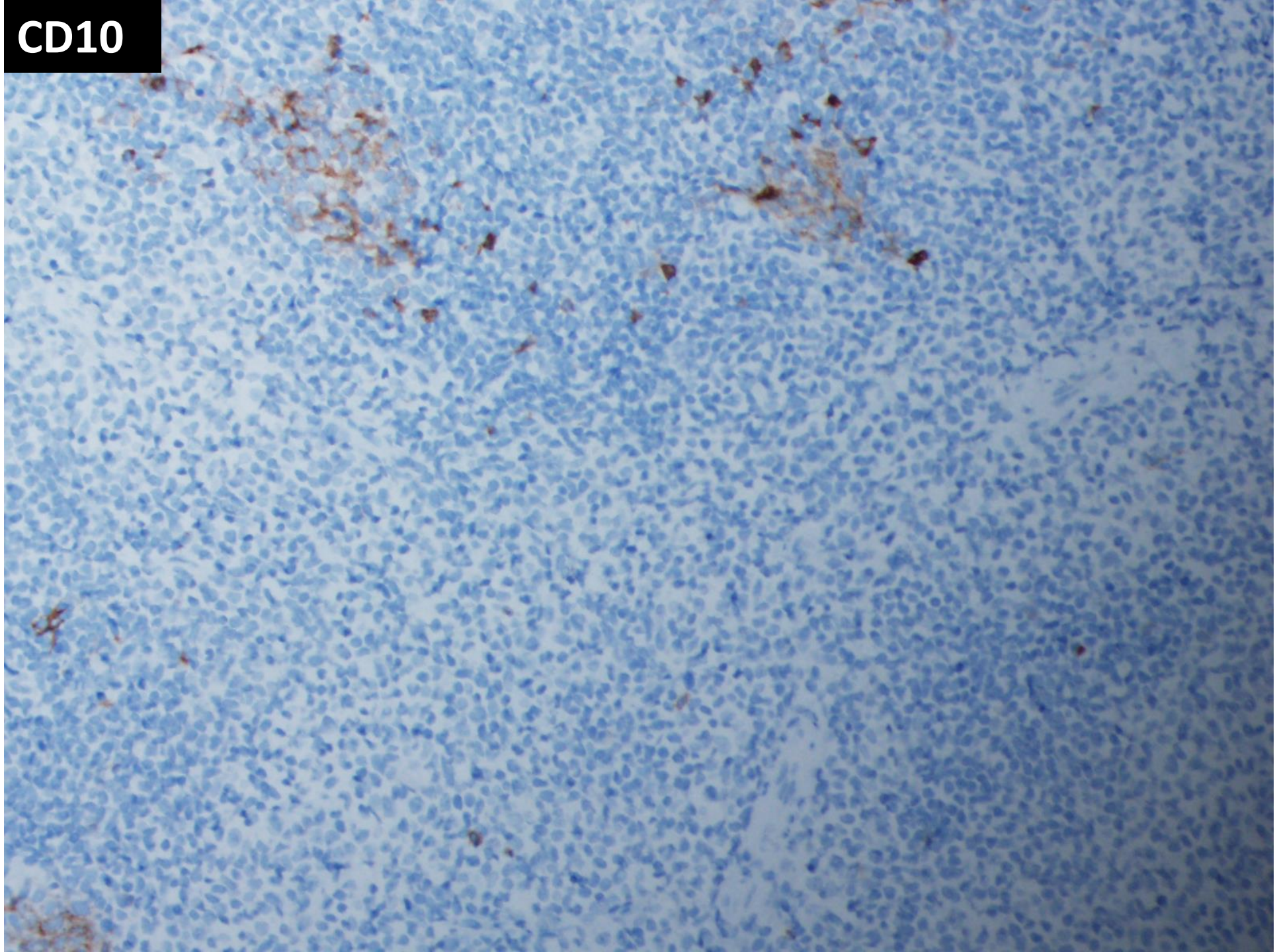
CD10

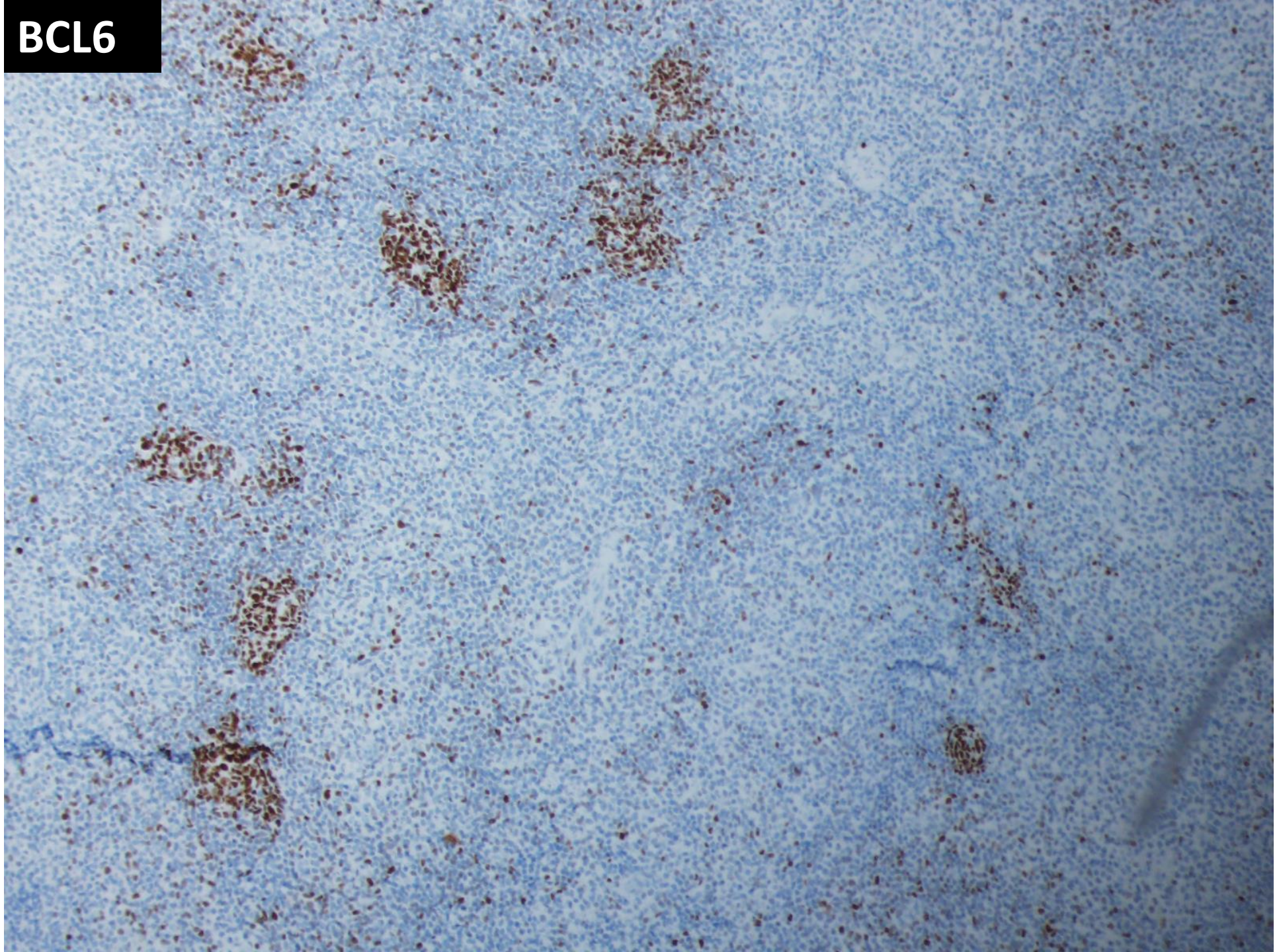
BCL6

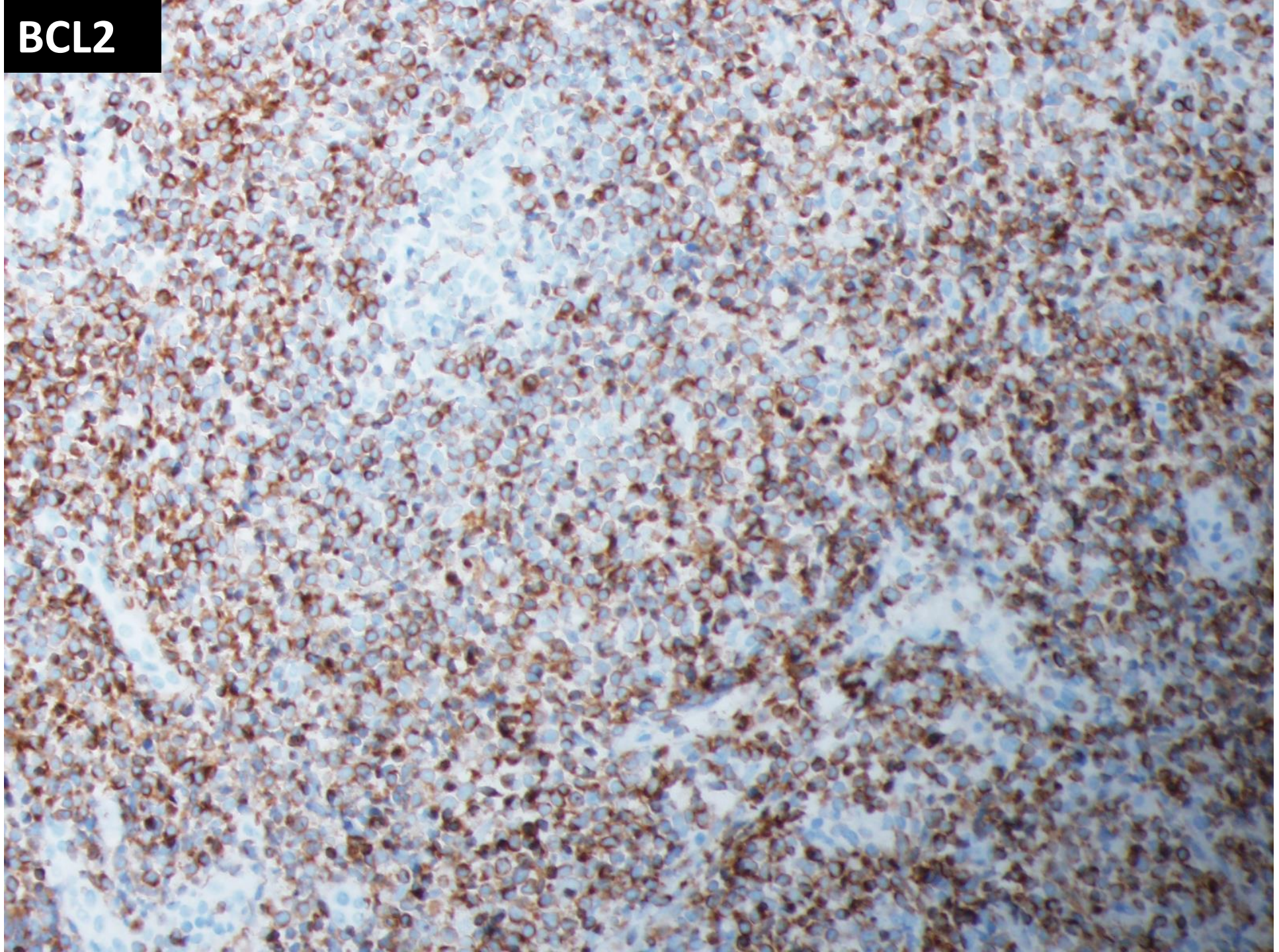
BCL2

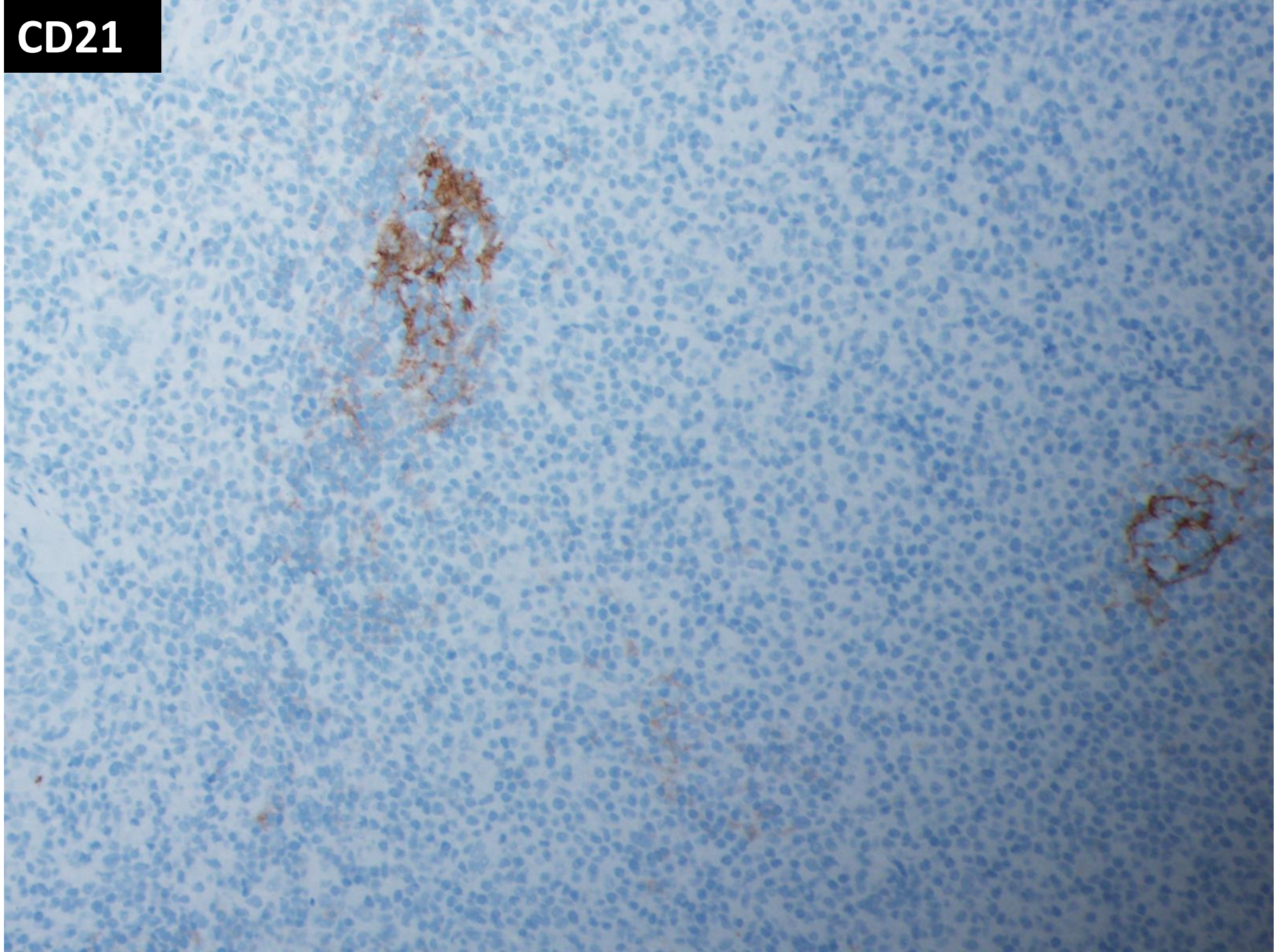
CD21

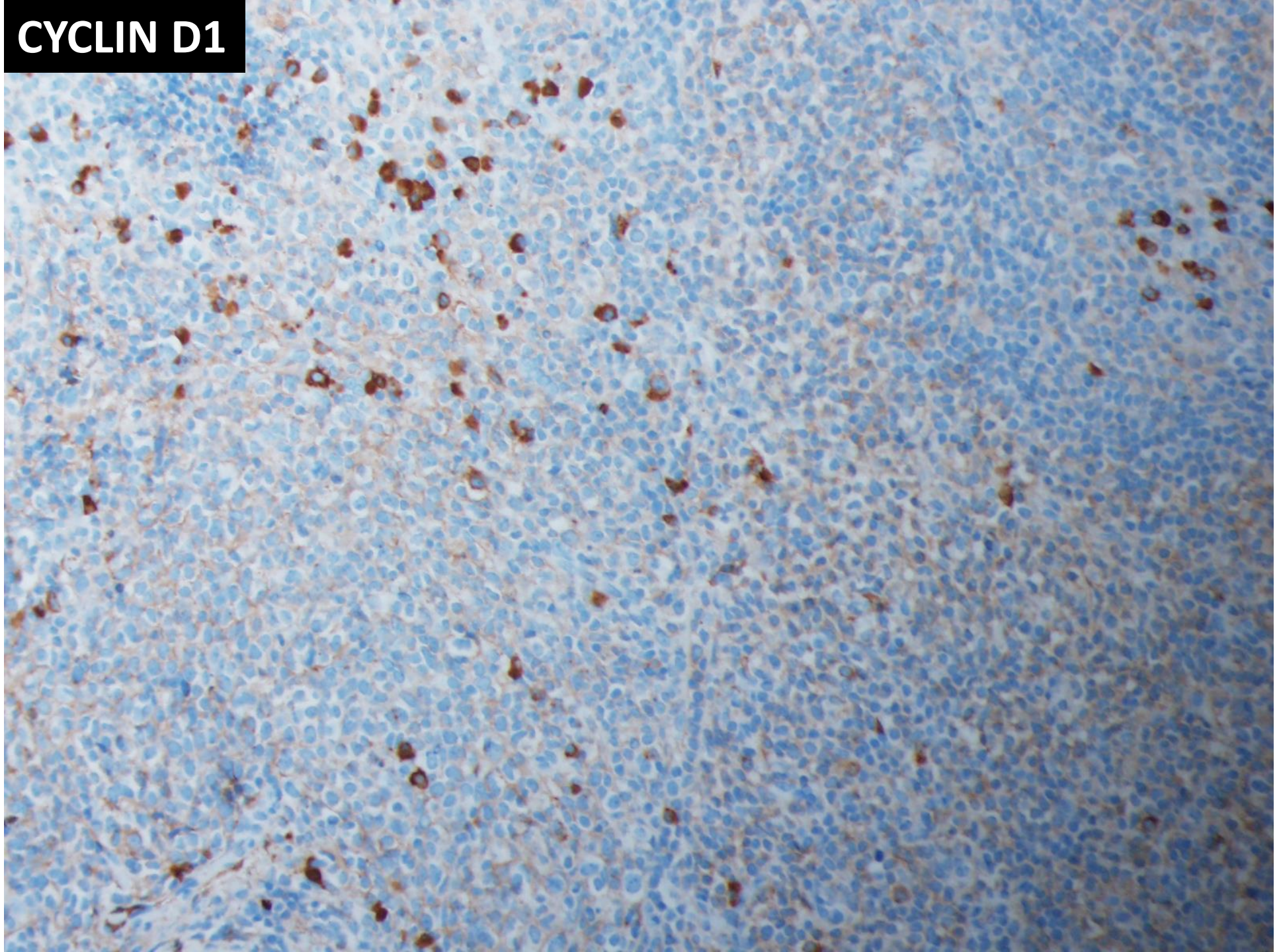
CYCLIN D1

QUESTIONS

1. **ANY ADDITIONAL HISTOLOGICAL OR MOLECULAR INVESTIGATIONS NEEDED ?**

2. **WHAT IS THE DIAGNOSIS?**