MGG



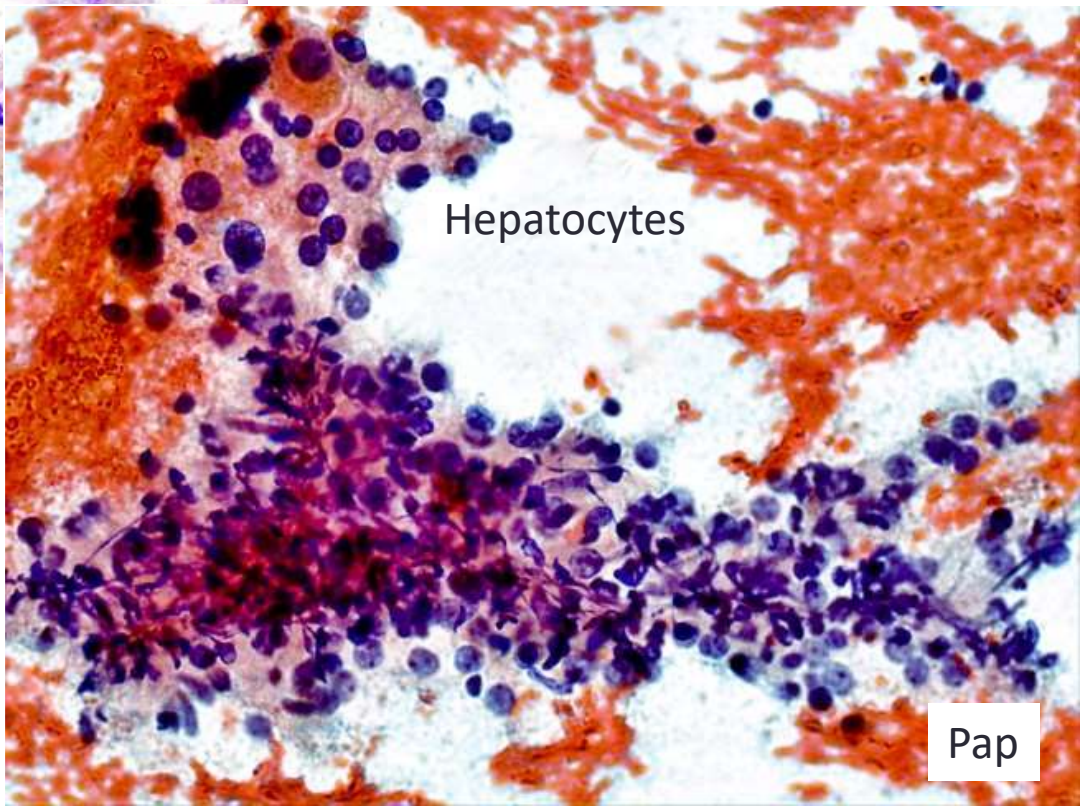

Hepatocytes

Pap

FNAC of liver mass



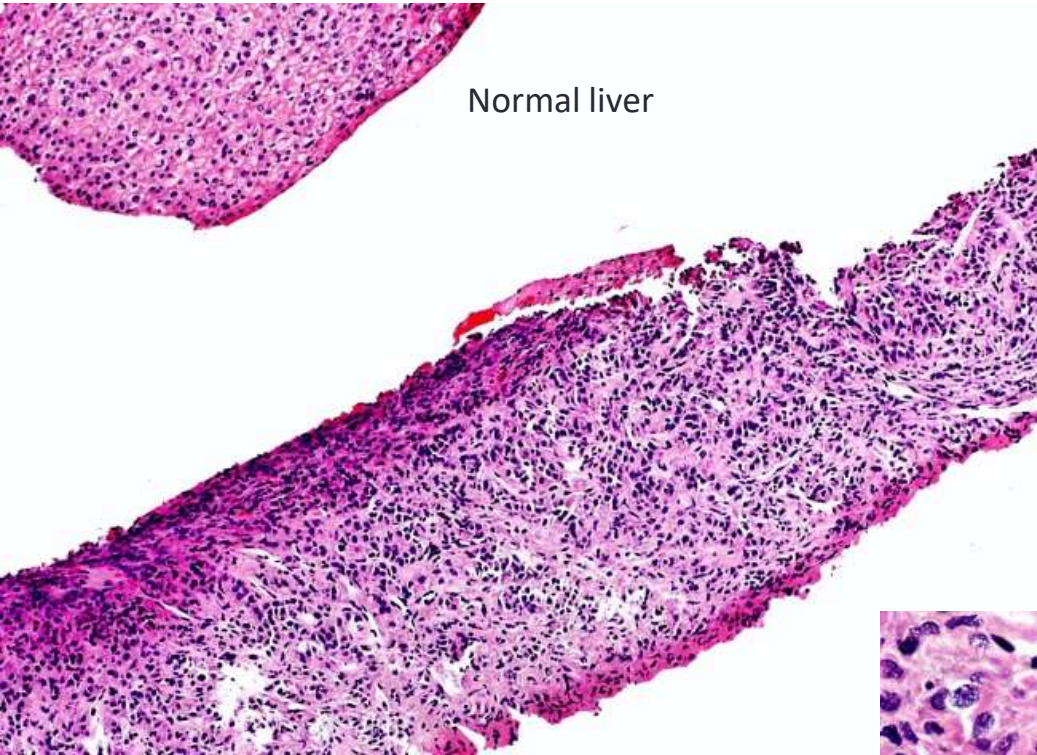

Normal liver

Core biopsy of liver mass



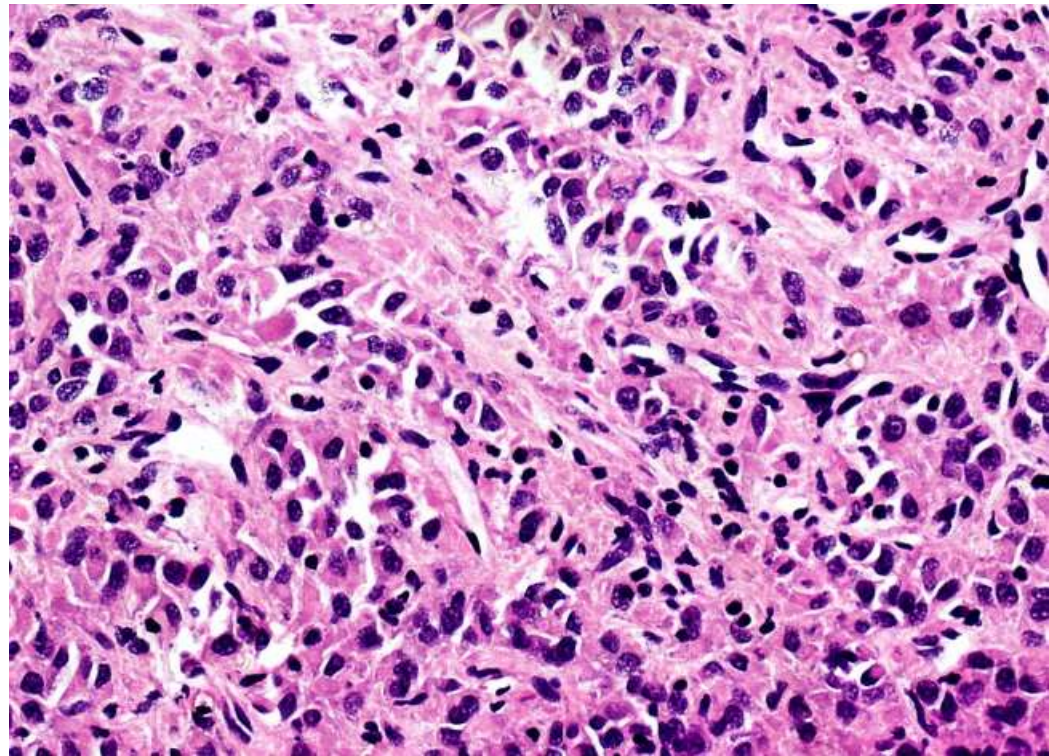

Case 5 A Great Mimic

- Describe the cytological and histological findings.
- What pattern(s) does the tumor exhibit?
- List the immunohistochemical stains that you would request in order of priority.
- Do you think there is any link between the small bowel surgery and the liver lesions?