

DOUGLASS HANLY MOIR  
PATHOLOGY

# IAPMD 2026 Case Discussion Session

Associate Professor Kenneth Lee  
Anatomical Pathologist

**Case 3**

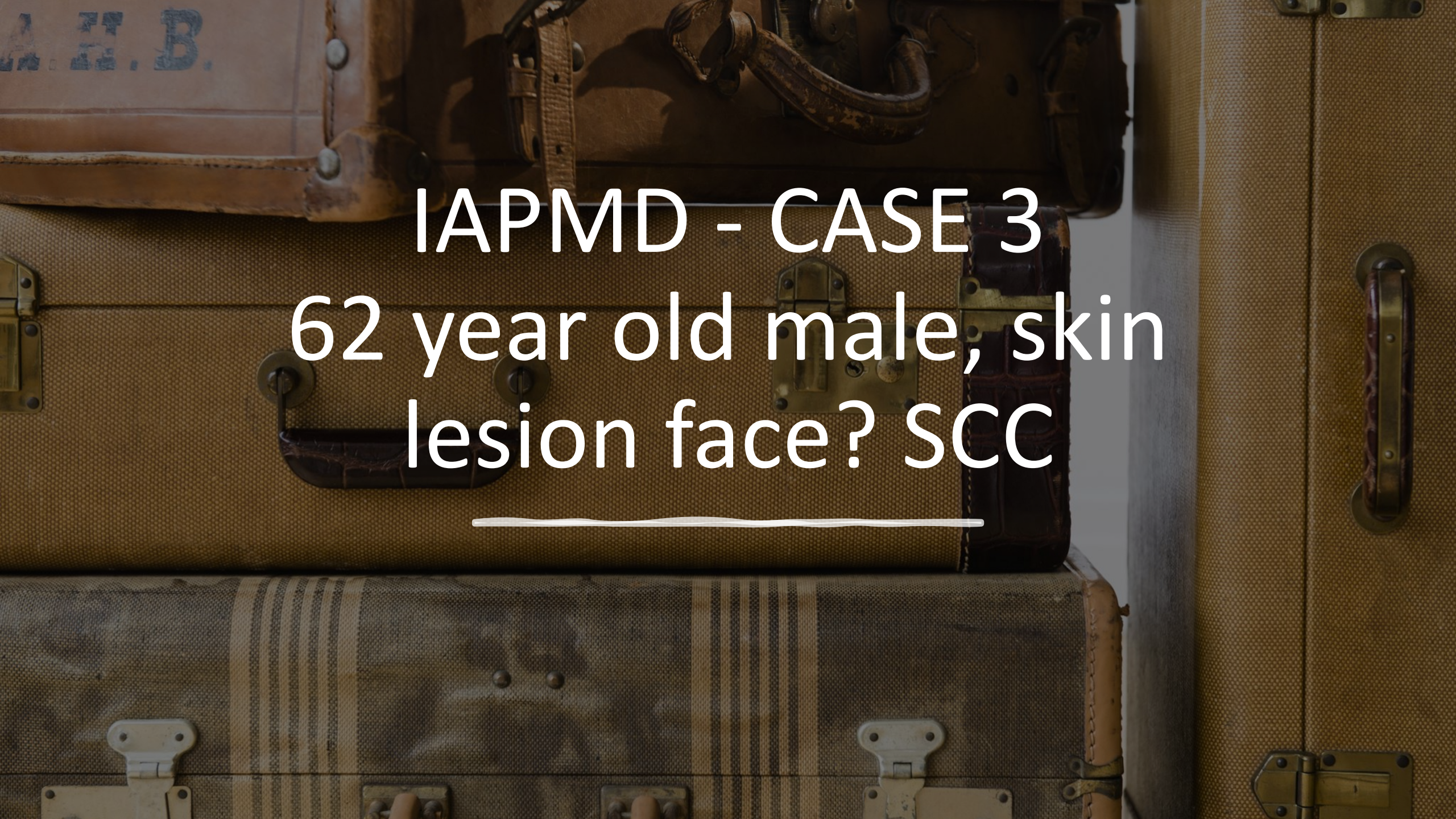

A stack of vintage suitcases. The top suitcase is brown leather with a metal handle and a metal latch. The middle suitcase is brown with a metal handle and a metal latch. The bottom suitcase is brown with a metal handle and a metal latch. The text "IAPMD - CASE 3" is overlaid on the middle suitcase. The text "62 year old male, skin" is overlaid on the middle suitcase. The text "lesion face? SCC" is overlaid on the middle suitcase.

IAPMD - CASE 3  
62 year old male, skin  
lesion face? SCC

---

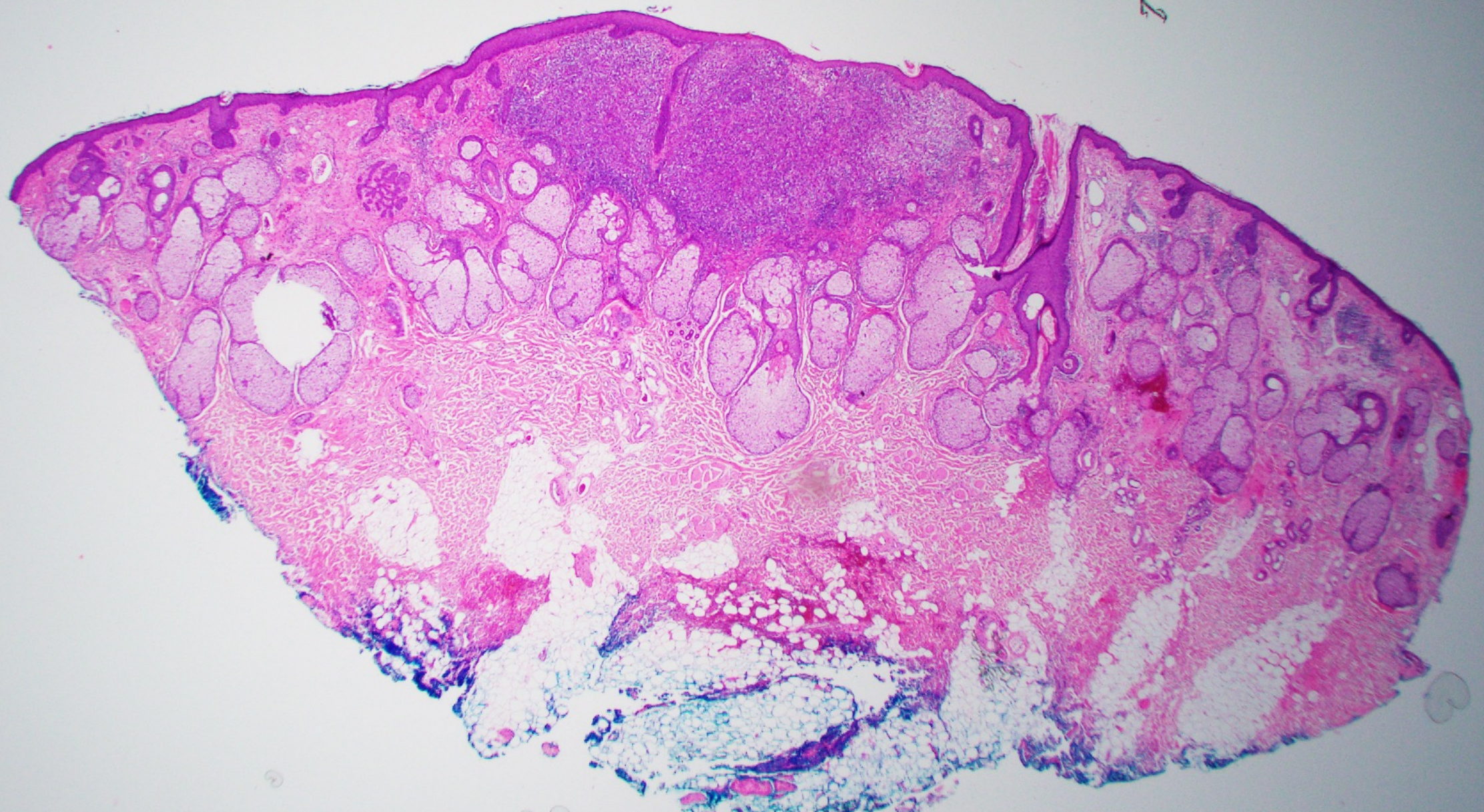

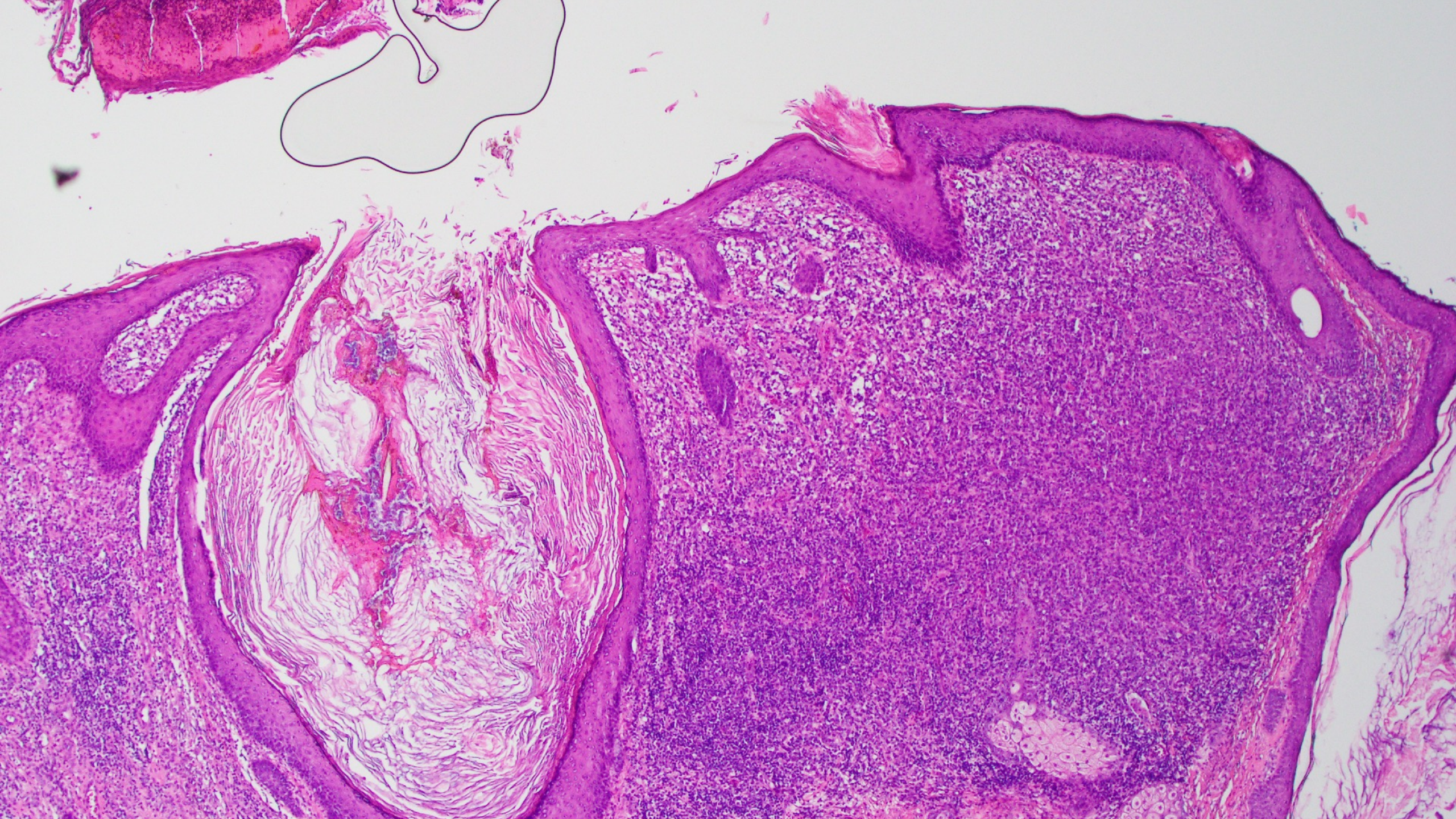

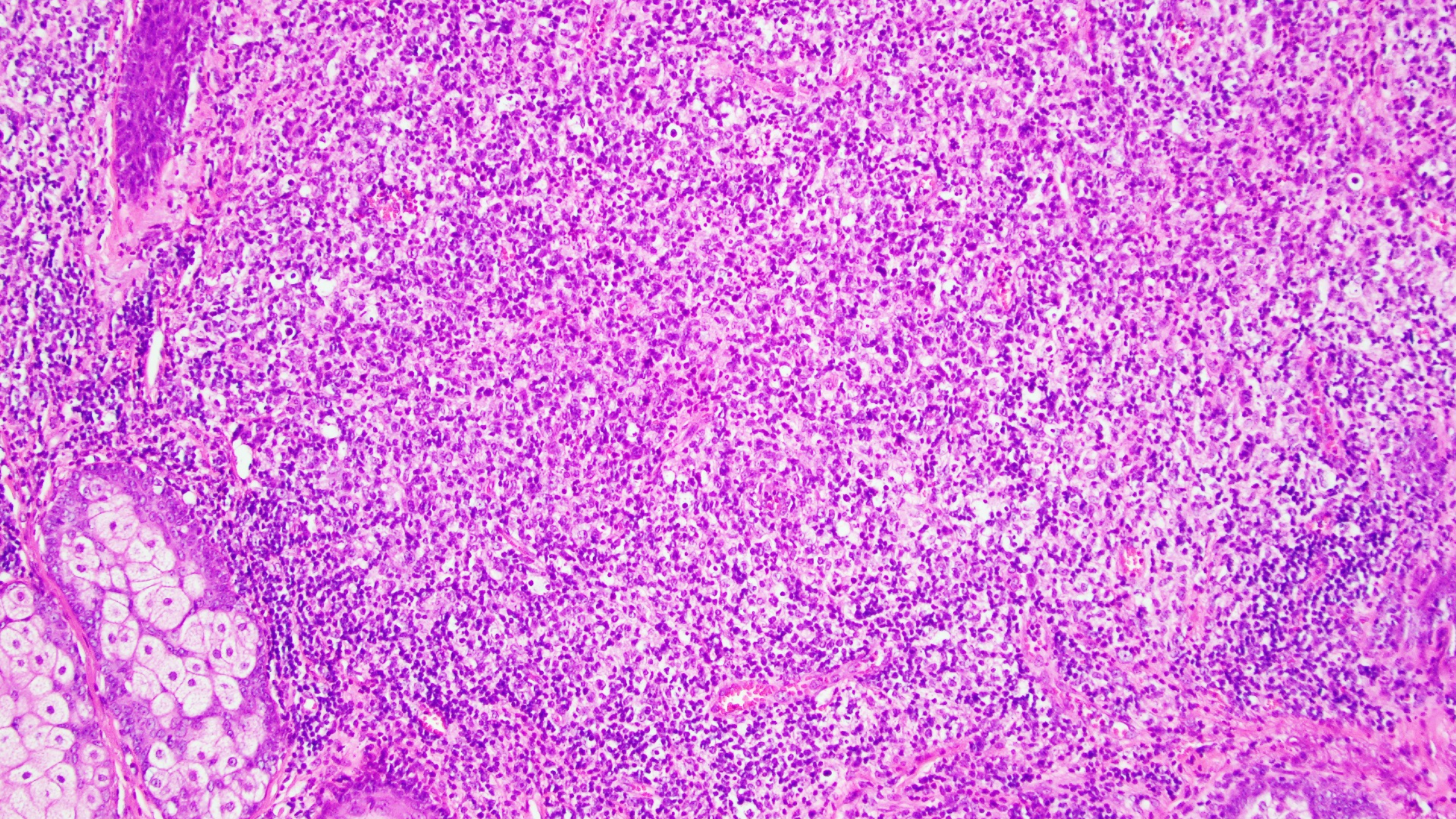

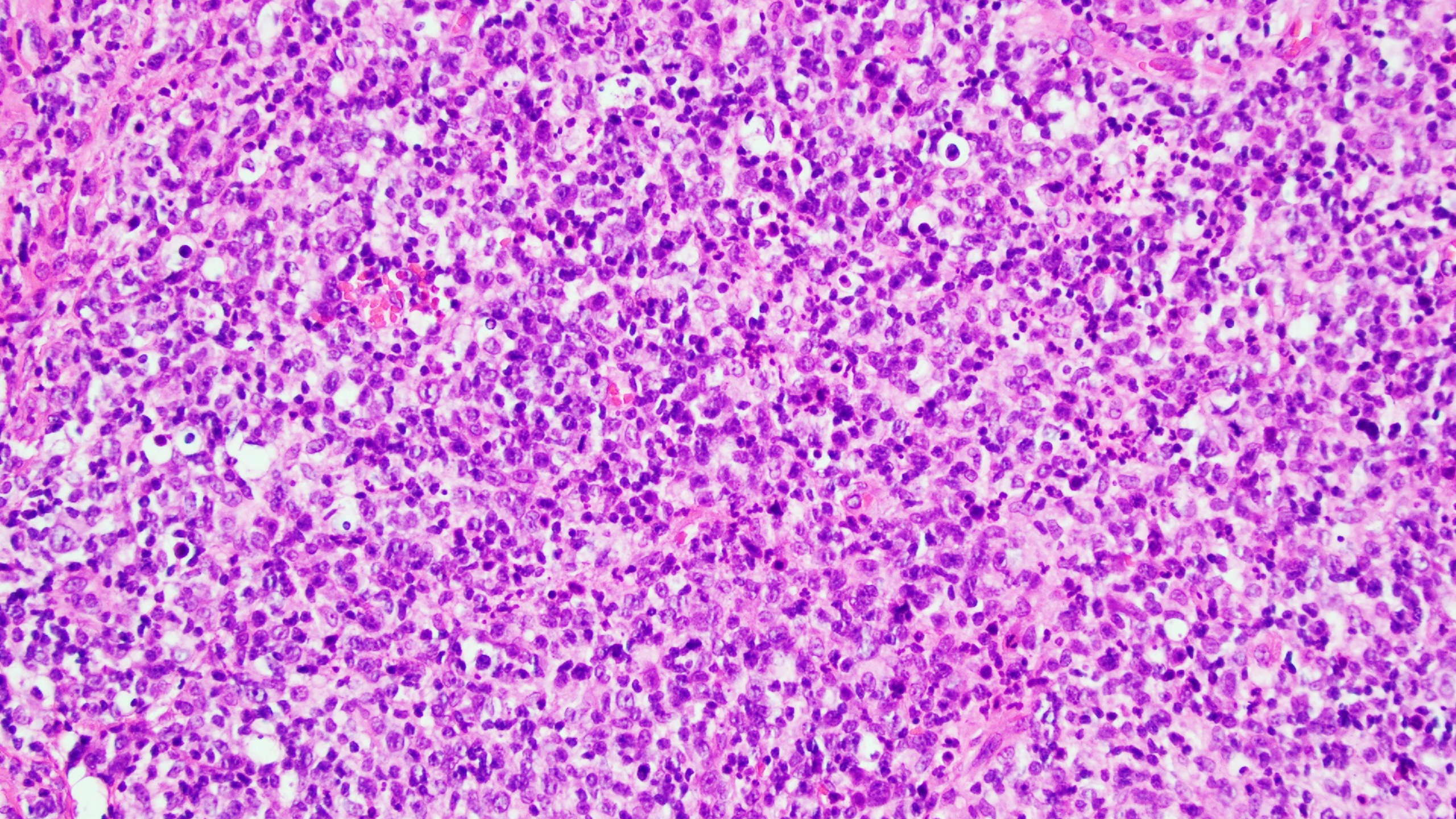

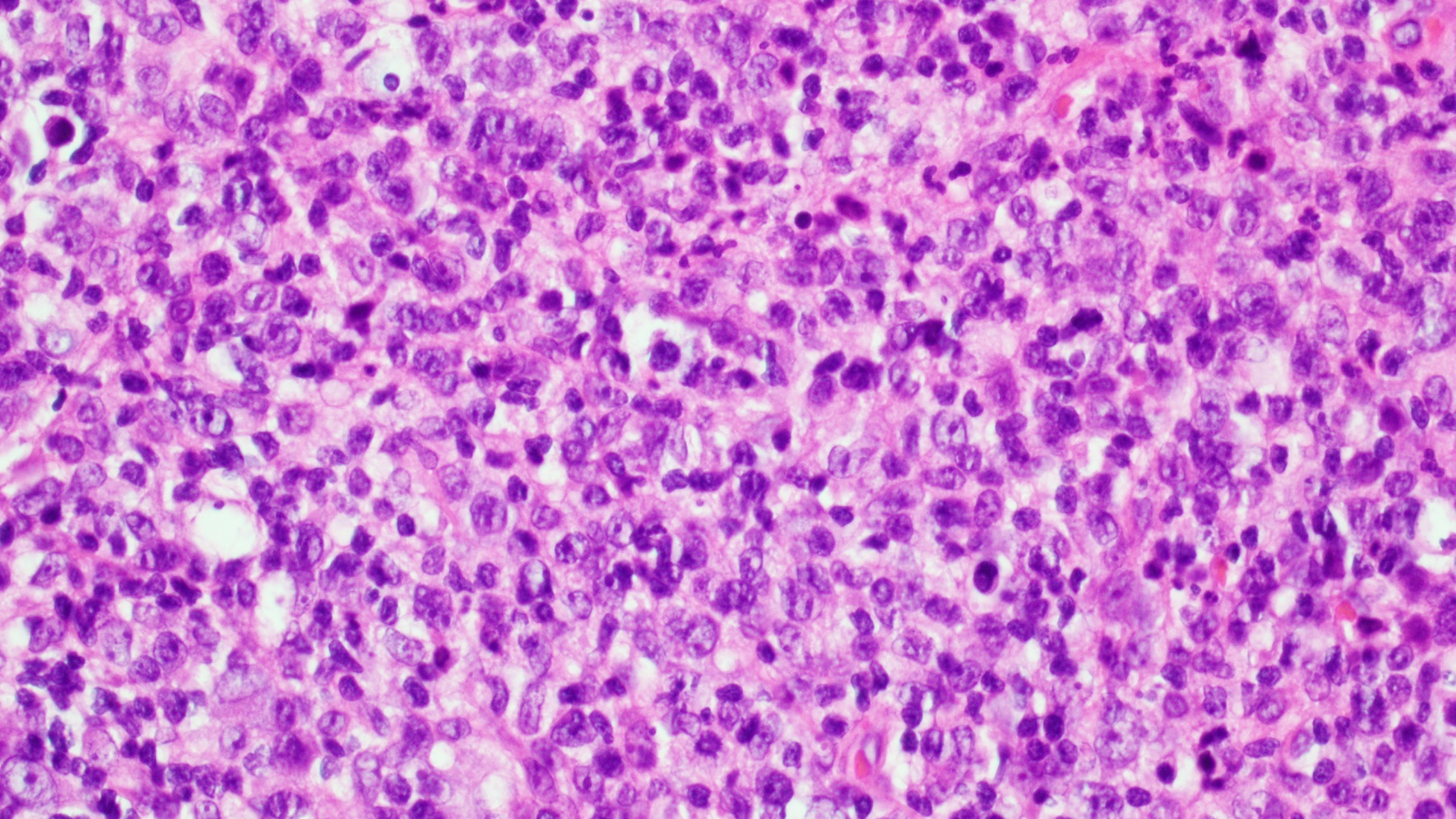

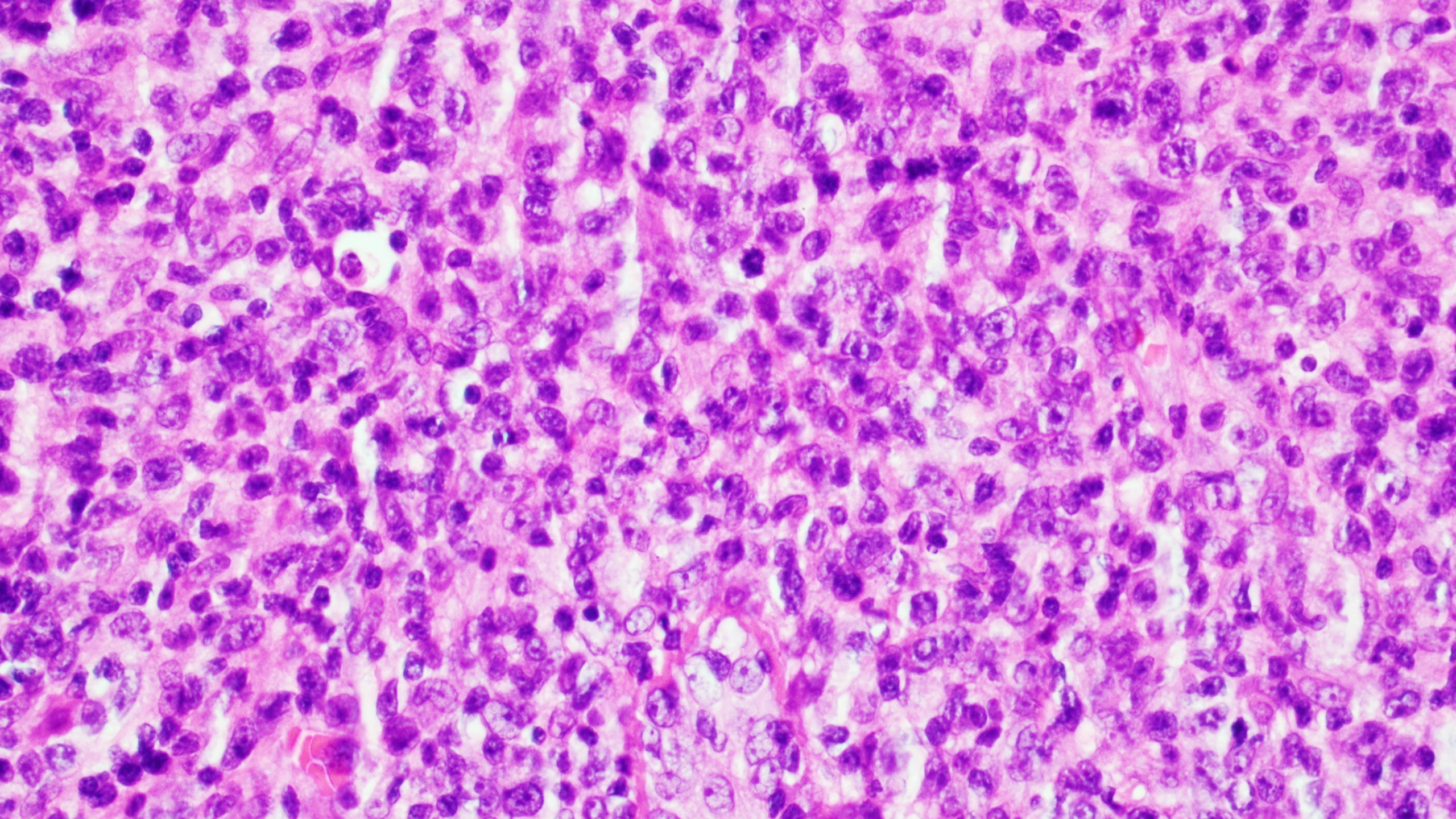

CD20



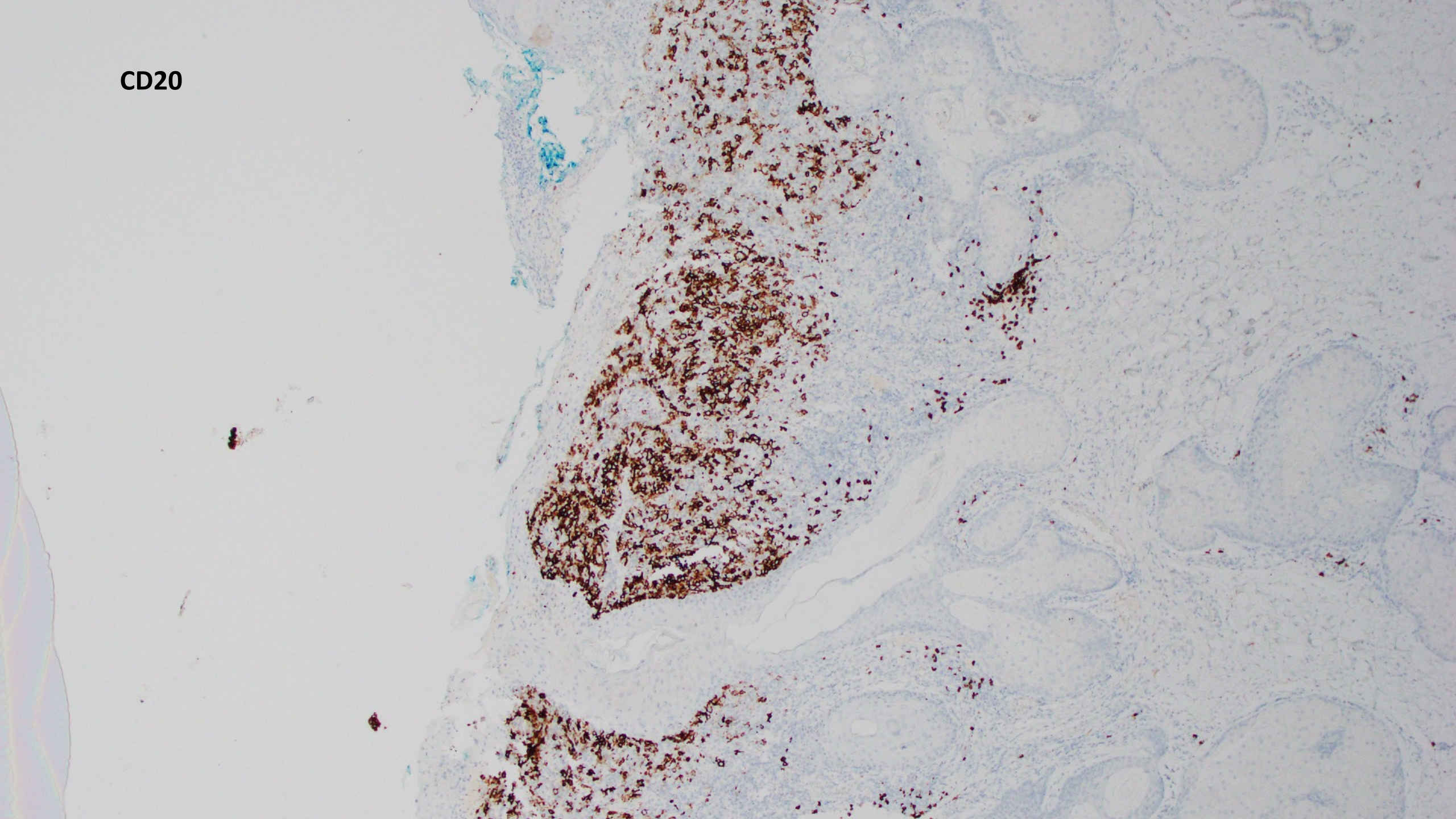

CD20

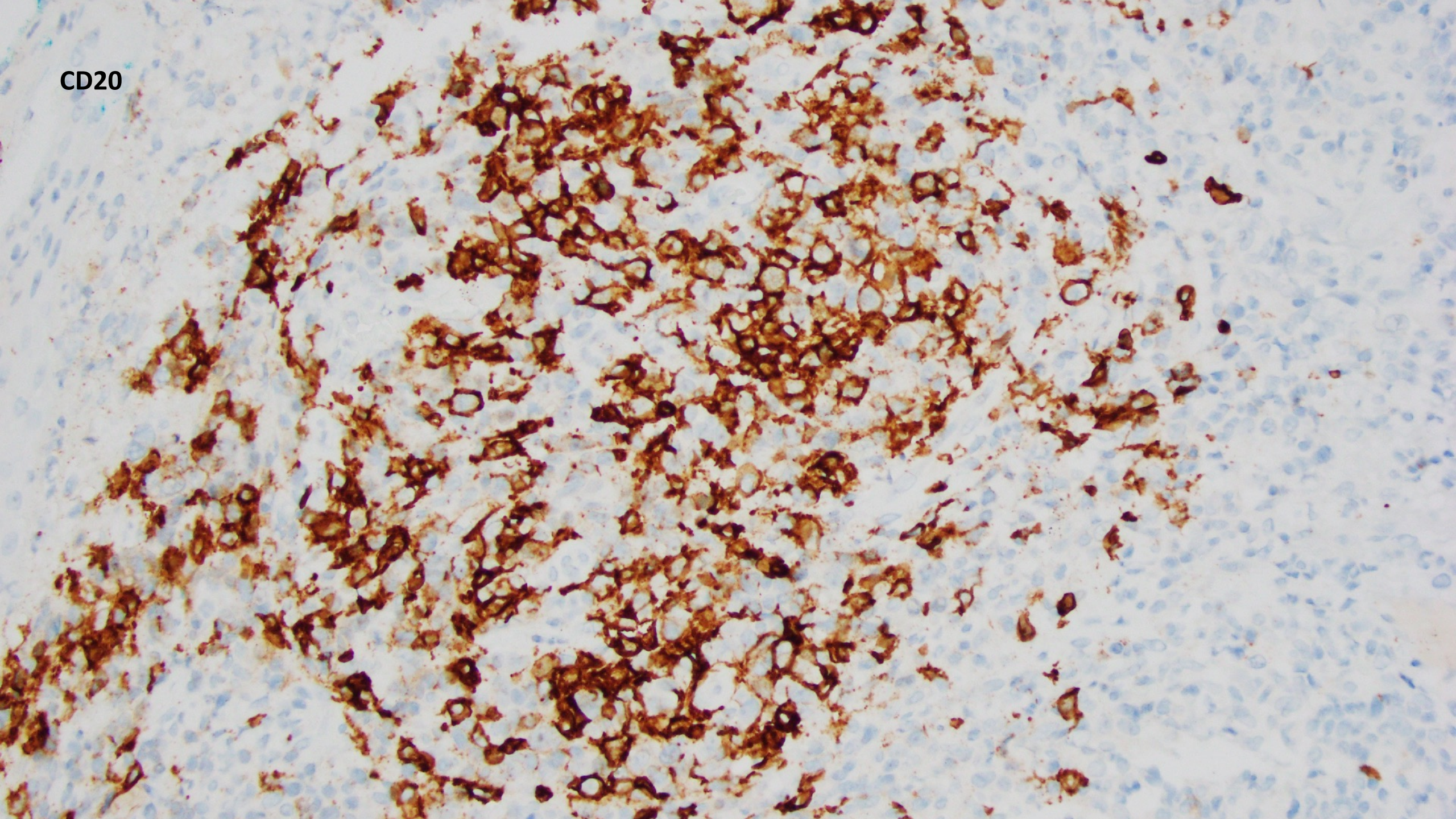

CD3

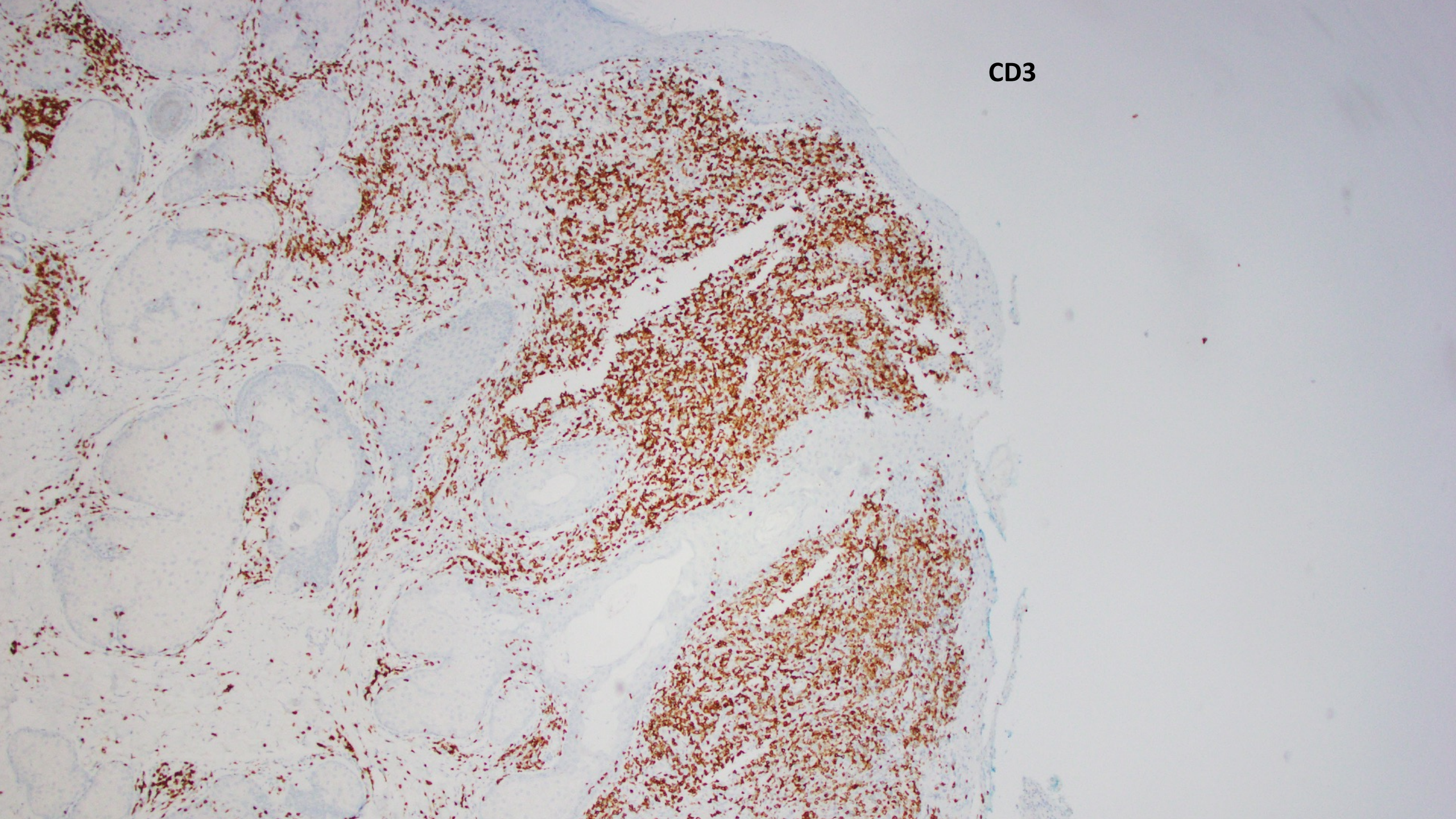

CD3





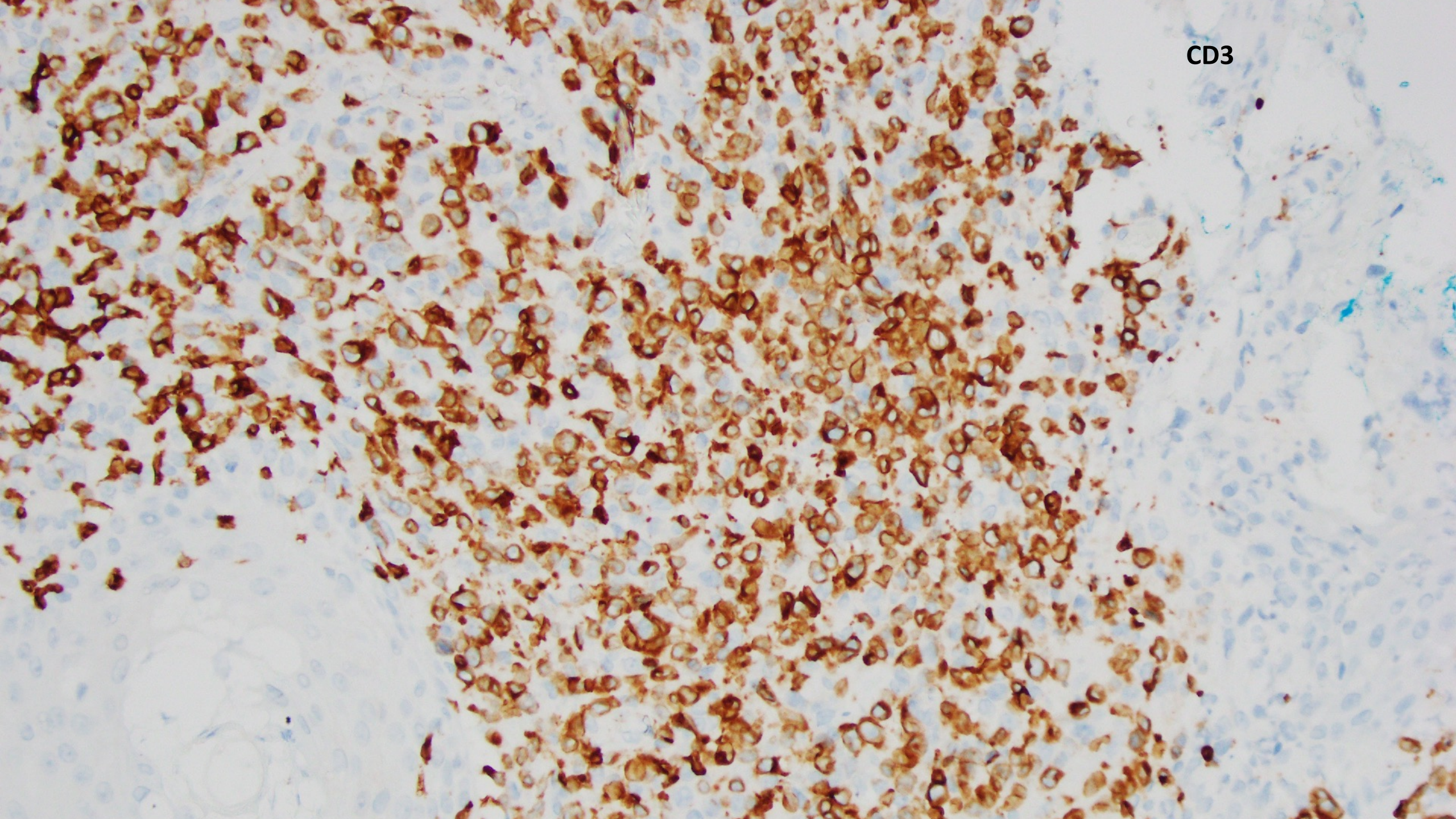

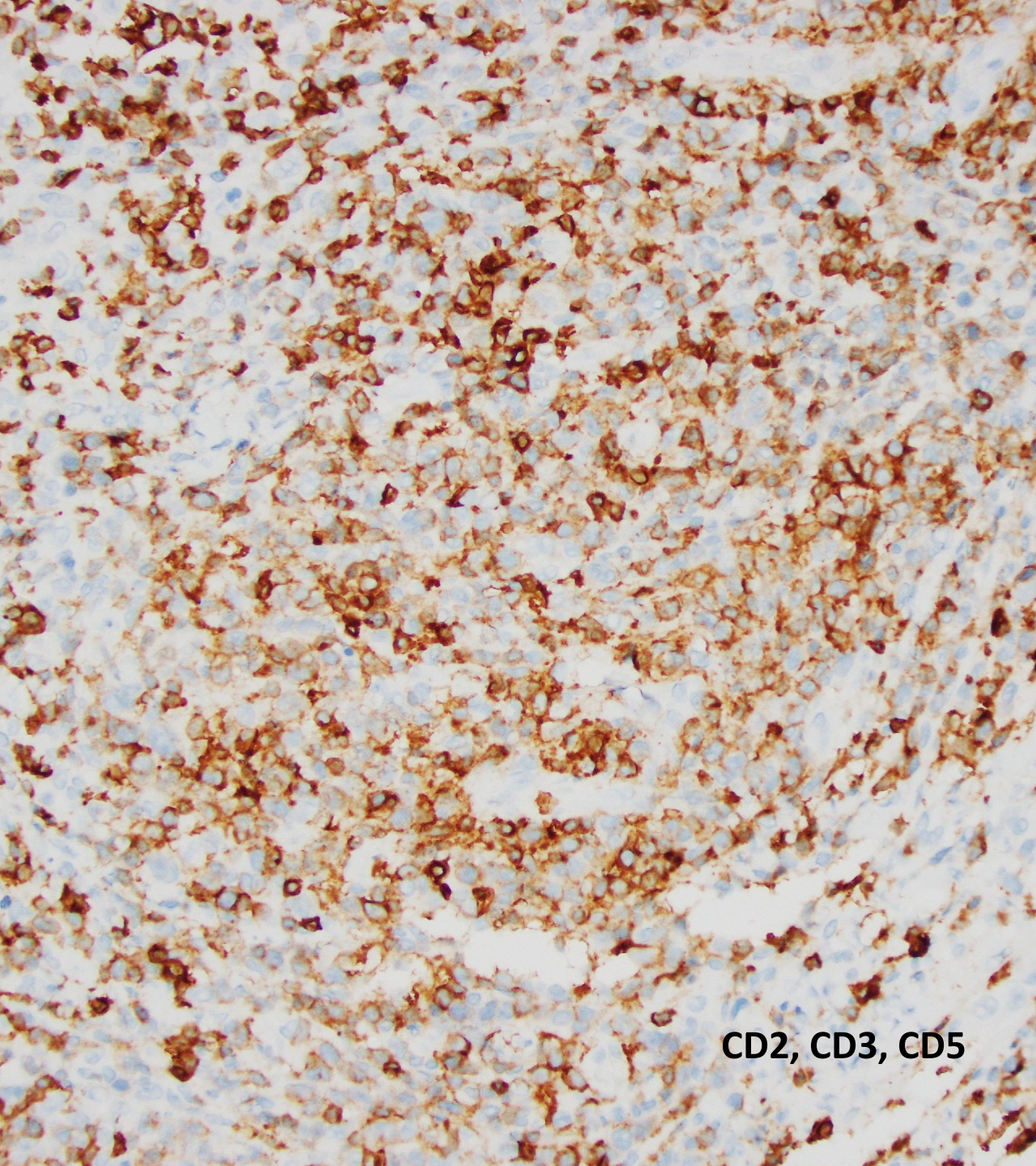

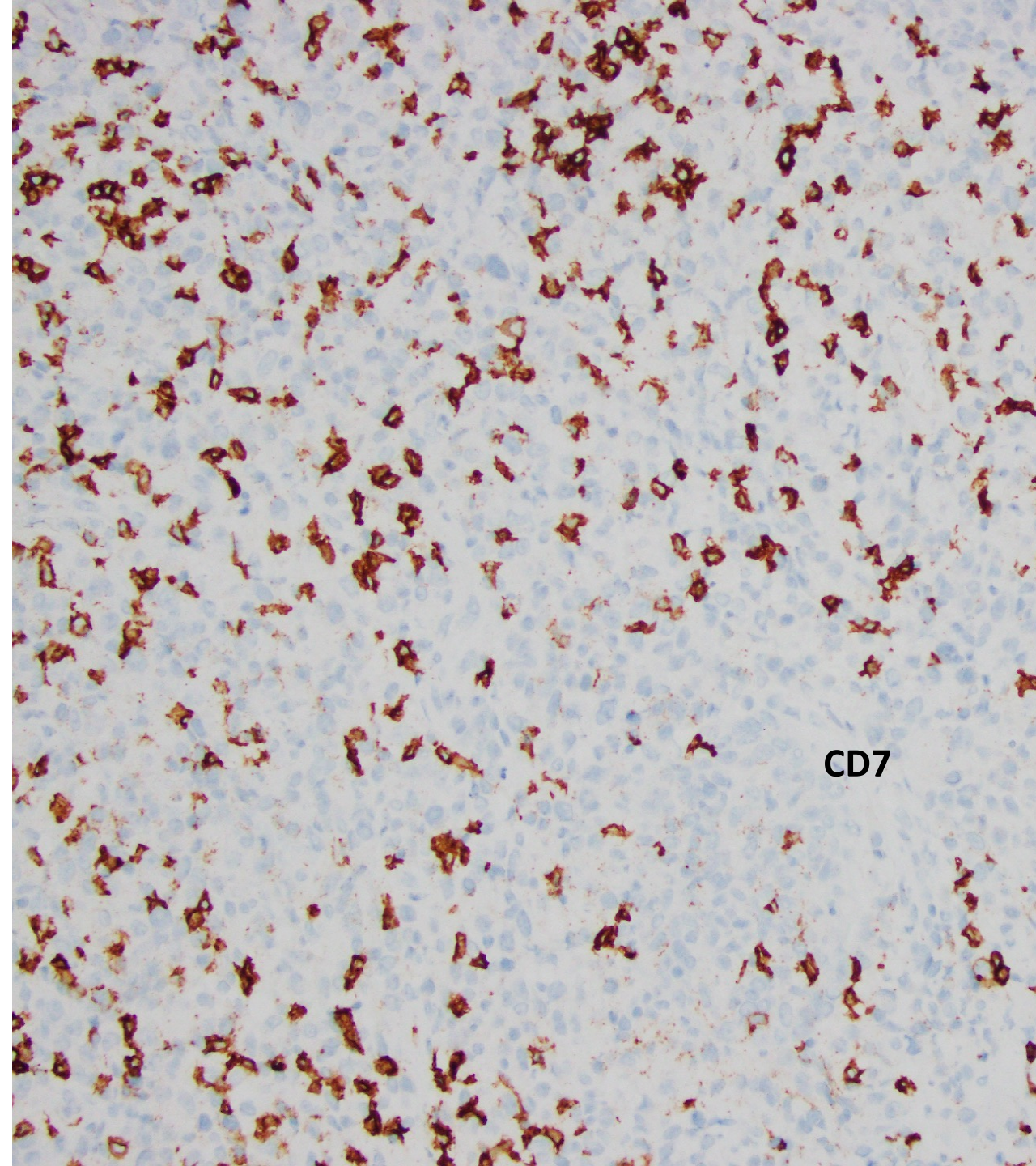

CD4



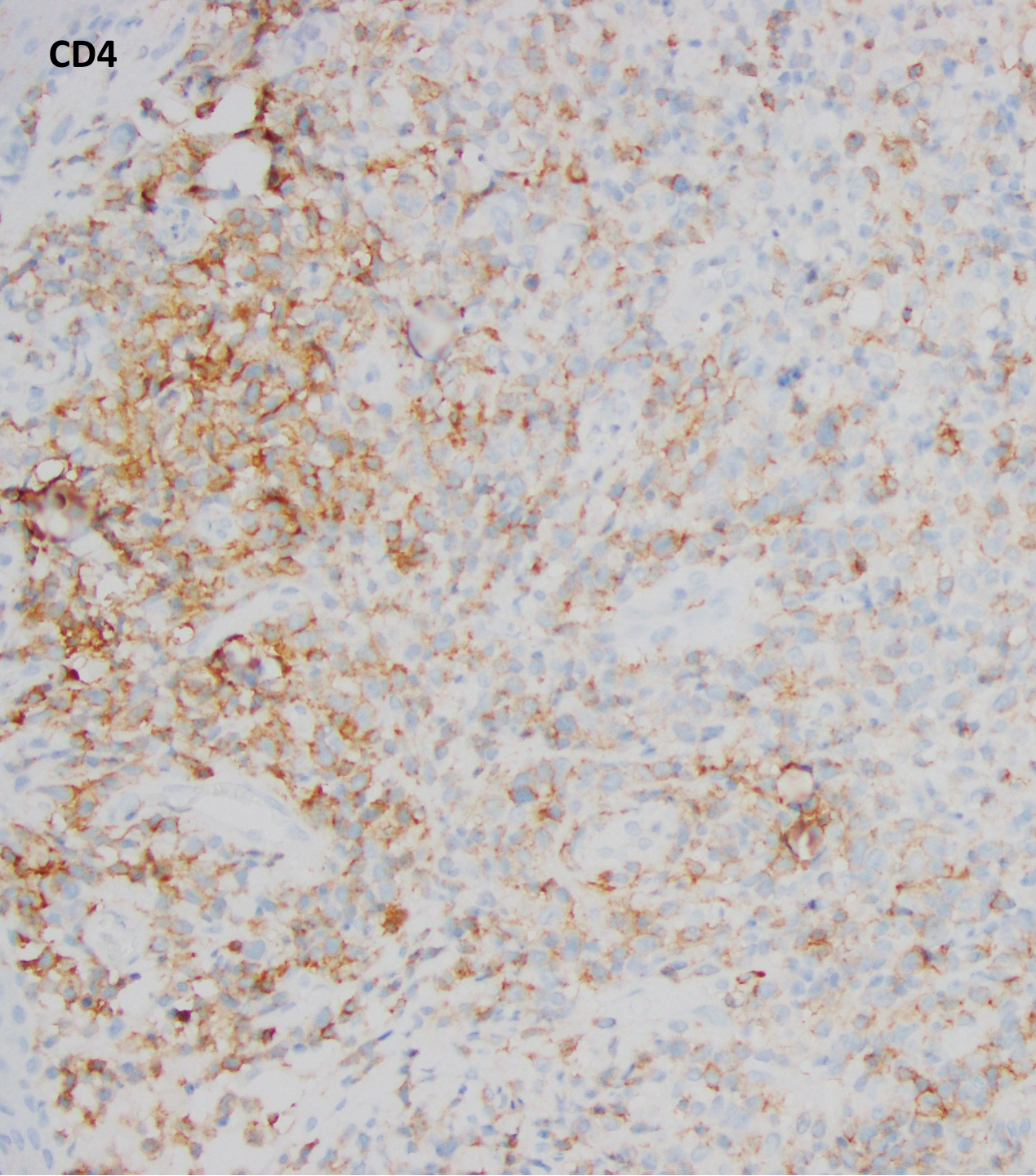

CD8

